

Gills Removed &  
Visceral Mass Opened



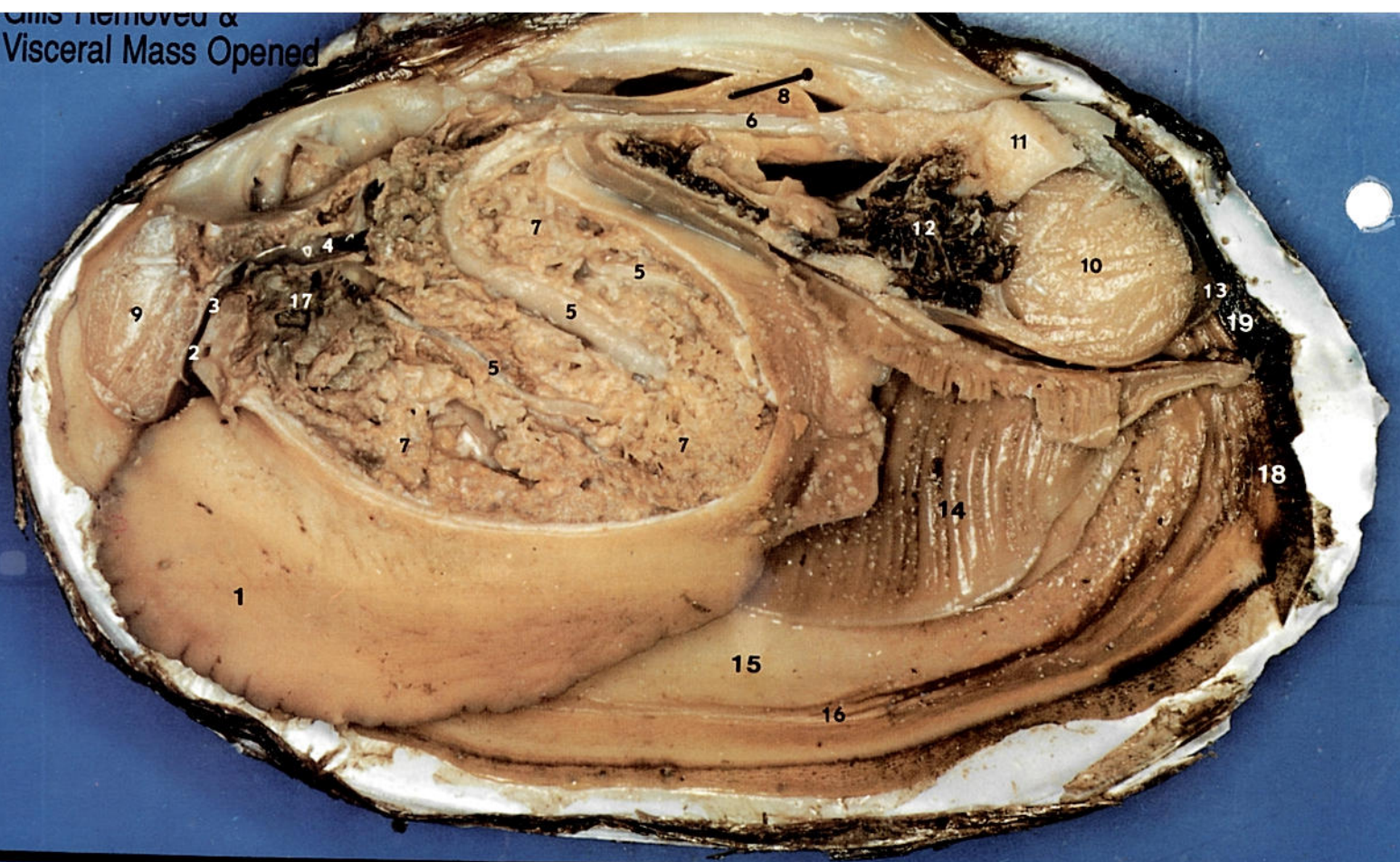

Anterior



Posterior

- |                               |                      |
|-------------------------------|----------------------|
| 1. foot                       | 19. excurrent siphon |
| 2. mouth                      | 20. umbo             |
| 3. esophagus                  | 21. growth line      |
| 4. stomach                    | 22. pallial line     |
| 5. intestine                  | 23. cardinal tooth   |
| 6. rectum                     |                      |
| 7. gonads                     |                      |
| 8. ventricle of heart         |                      |
| 9. anterior adductor muscle   |                      |
| 10. posterior adductor muscle |                      |
| 11. posterior foot retractor  |                      |
| 12. kidney                    |                      |
| 13. anus                      |                      |
| 14. gill                      |                      |
| 15. mantle                    |                      |
| 16. pallial muscle            |                      |
| 17. digestive gland           |                      |
| 18. incurrent siphon          |                      |

BioCam Communications Inc.

Box 417, Sta. A.  
Kelowna, B.C.  
Canada V1Y 7N8

Box 8110-12  
Blaine, WA 98230  
U.S.A.

Copyright © 1990 Gordon Peachey

PRINTED IN CANADA  
EHMANN PRINTING LTD., KELOWNA, B.C.

